PC

**Panchavati Care Hospital**
Multispeciality hospital · 24 x 7 emergency

Peth Road, Panchavati, Nashik 422003
Tel: +91 253 262 9000
ipd@panchavaticare.example

# X-RAY CHEST PA VIEW

| | | | |
|---|---|---|---|
| Patient Name | **: Mrs. Sunita Deshmukh** | Accession No. | : PC-XR-26-08035 |
| Age / Sex | : 58 Y / Female | Modality | : Computed radiography (CR) |
| Patient ID | : GMS-10233 | Study Date | : 03/08/2026 |
| Referred By | : Dr. Ananya Rao | Reported | : 03/08/2026 01:30 PM |

## CLINICAL DETAILS

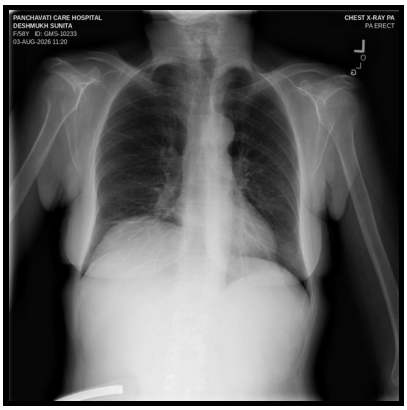
Fever with cough and right-sided chest pain for 4 days. Diabetic.

## FINDINGS

Patchy homogeneous opacity in the right lower zone with air bronchograms, obscuring the right hemidiaphragm medially. Left lung clear. Cardiac size normal. Costophrenic angles clear.

## IMPRESSION

**1. Right lower lobe consolidation — likely infective. Follow-up radiograph after treatment advised.**



Key image

*Kindly correlate clinically. Not valid for medico-legal purposes.*

**Dr. Sanjay Wagh**
MD (Radiology)